Figure 17-1b Superficial thigh muscles, medial surface.
 1. Sartorius (sar-TOR-ë-us)
 2. Gracilis (gra-SIL-is)
 3. Adductor muscles (femoral triangle)
 4. Blood vessels (femoral triangle)
 5. Spermatic cord
 6. Scrotum



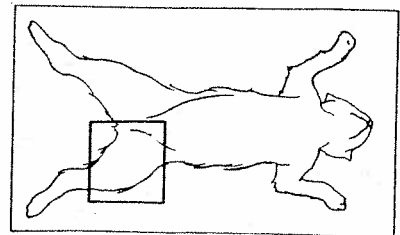

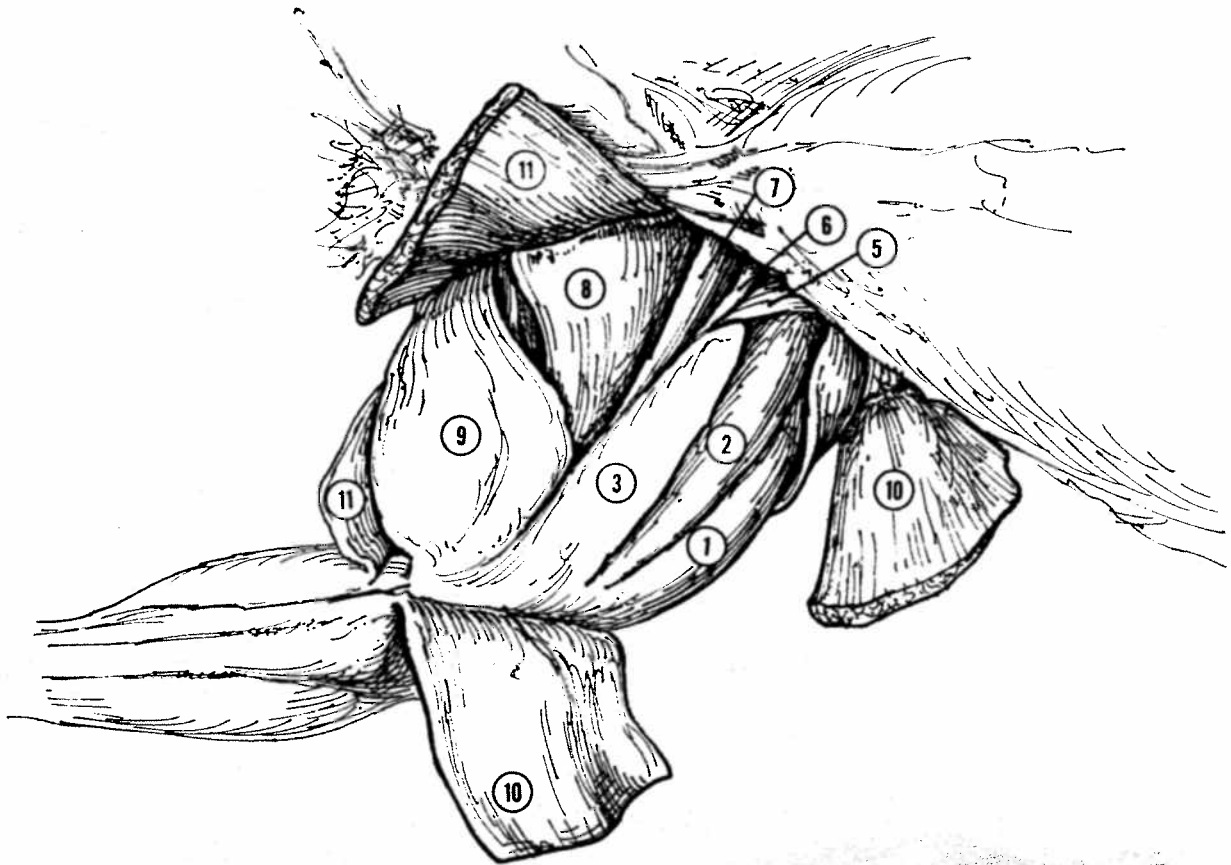

Figure 17-2b Deep thigh muscles, medial view.

1. Vastus lateralis (VAS-tus la'-ter-AL-is)
2. Rectus femoris (REK-tus FEM-or-is)
3. Vastus medialis
4. Vastus intermedius (not shown)
5. Iliopsoas (il'-ë-ö-SÖ-as)
6. Pectineus (pek-TIN-ë-us)
7. Adductor longus
8. Adductor femoris
9. Semimembranosus (sem'-ë-mem-bre-NÖ-sus)
10. Sartorius (reflected)
11. Gracilis (reflected)



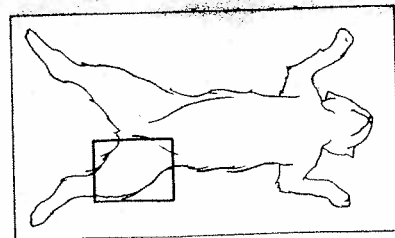

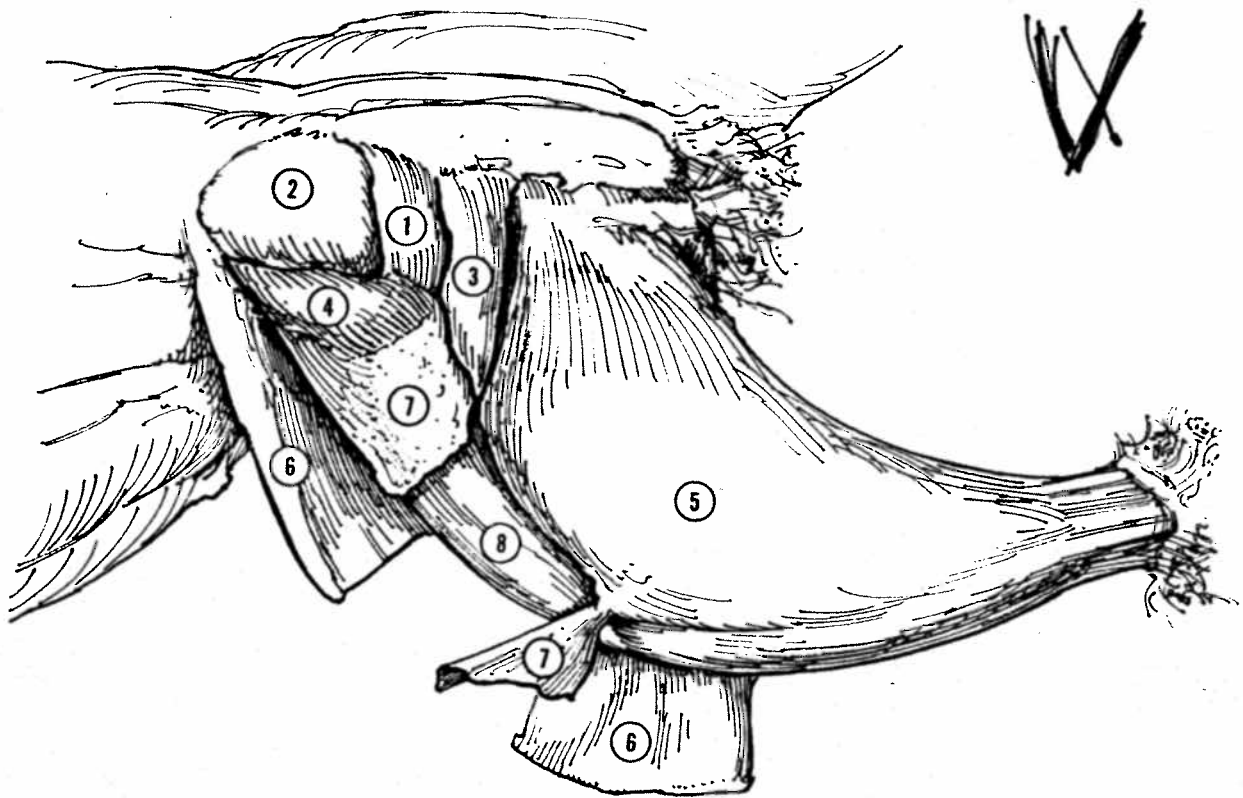

Figure 17-3b Superficial thigh muscles and hip muscles, lateral view.

1. Gluteus maximus (GLOO-tē-us MAX-i-mus)
2. Gluteus medius (GLOO-tē-us MĒ-dē-us)
3. Caudofemoralis (kaw'-dō-fem'-or-AL-is)
4. Tensor fasciae latae
5. Biceps femoris (Bī-seps FEM-or-is)
6. Sartorius
7. Fascia lata (transected to expose vastus lateralis)
8. Vastus lateralis



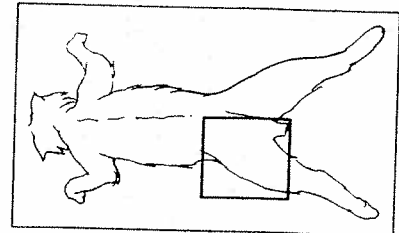

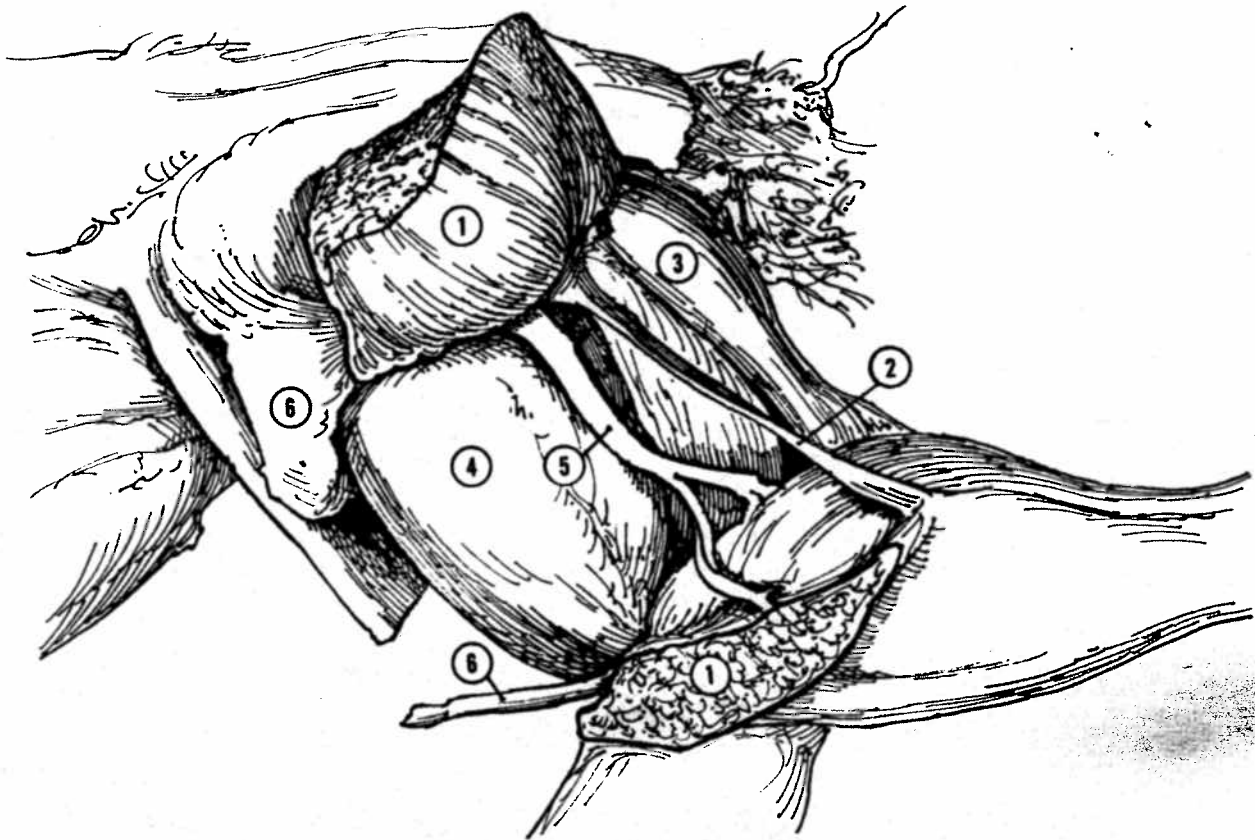

Figure 17-4b Deep thigh muscles, lateral view.
 1. Biceps femoris (reflected)
 2. Tenuissimus (ten'-yoo-ISS-i-mus)
 3. Semitendinosus
 4. Vastus lateralis
 5. Sciatic nerve
 6. Fascia lata (reflected)

